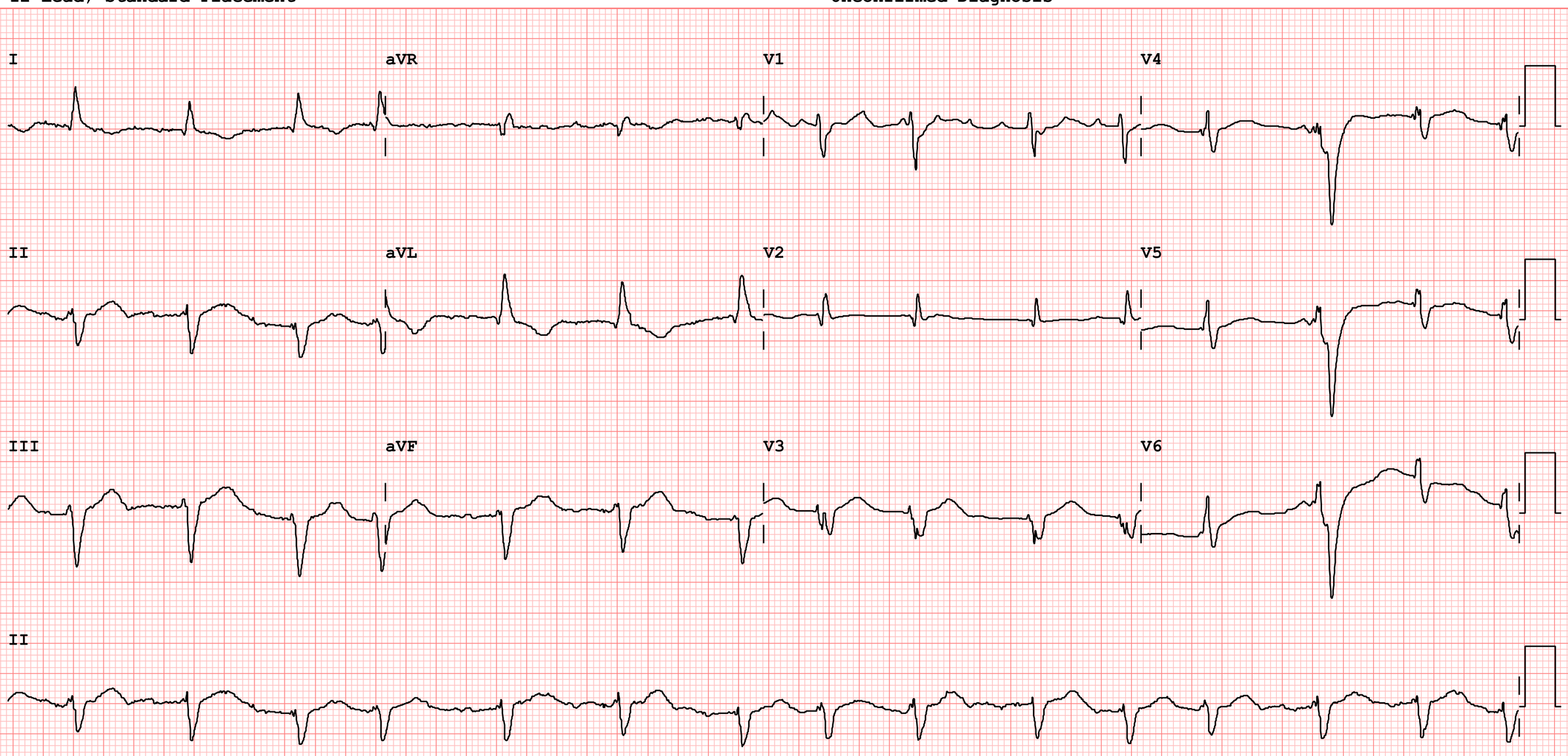
GORANTALA VENKATESHWARLU 29/08/2021 11:48:03

63 Years Male SRINIVASA HEART CENTRE,HNK,WGL.

Rate	90	. ATRIAL FLUTTER WITH PREDOMINANT 3:1 AV BLOCK	A-rate 272, multiple Ps
RR	667	. NONSPECIFIC IVCD WITH LAD	QRSd >120mS & LAD
PR		. CONSIDER ANTERIOR INFARCT	Q >30mS in V2-V5
QRSD	137	. ABNORMAL T, CONSIDER ISCHEMIA, LATERAL LEADS	T <-0.20mV, I aVL V5 V6
QT	451	. ST ELEVATION, CONSIDER INFERIOR INJURY	ST >0.08mV, II III aVF
QTcB	552		
QTcF	516		
--AXIS--			
P			
QRS	-63		
T	110		

- ABNORMAL ECG -

12 Lead; Standard Placement Unconfirmed Diagnosis



Device: Speed: 25 mm/sec Limb: 10 mm/mV Chest: 10.0 mm/mV F 60~ 0.15-150 Hz 100B CL P?